The background of the slide features a collection of teal-colored, three-dimensional geometric shapes, primarily pyramids and prisms, scattered across the right side. On the left side, there are three olive green, pill-shaped ovals arranged in two rows: one row of three at the top and one row of three at the bottom.

LAB 3

Dorsal, Lateral, & Ventral
External Anatomy

Dorsal Anatomy



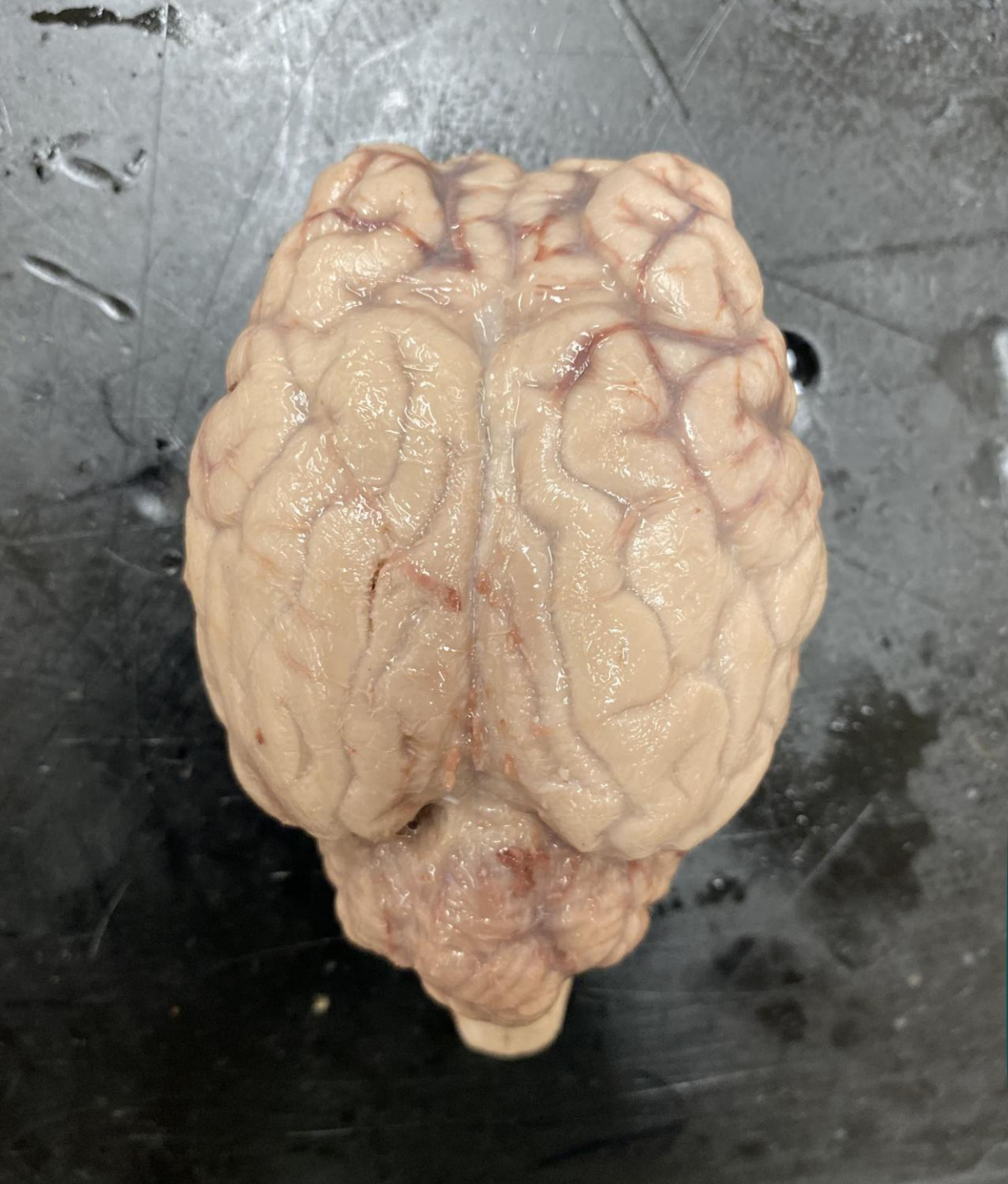

Dorsal Sulci/Fissures

1. Medial Longitudinal Fissure
2. Central Sulcus
3. Superior Frontal Sulcus
4. Dorsal Median Fissure



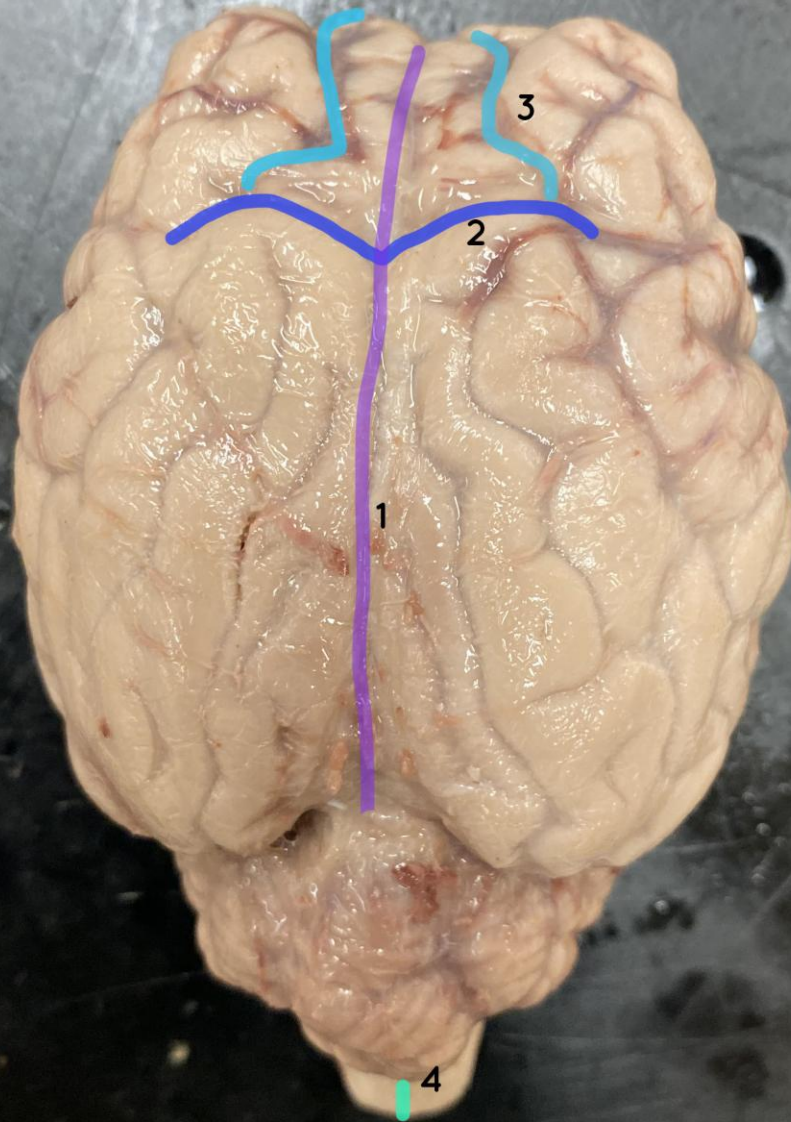

Dorsal Sulci/Fissures

- 1. Medial Longitudinal Fissure
- 2. Central Sulcus
- 3. Superior Frontal Sulcus
- 4. Dorsal Median Fissure



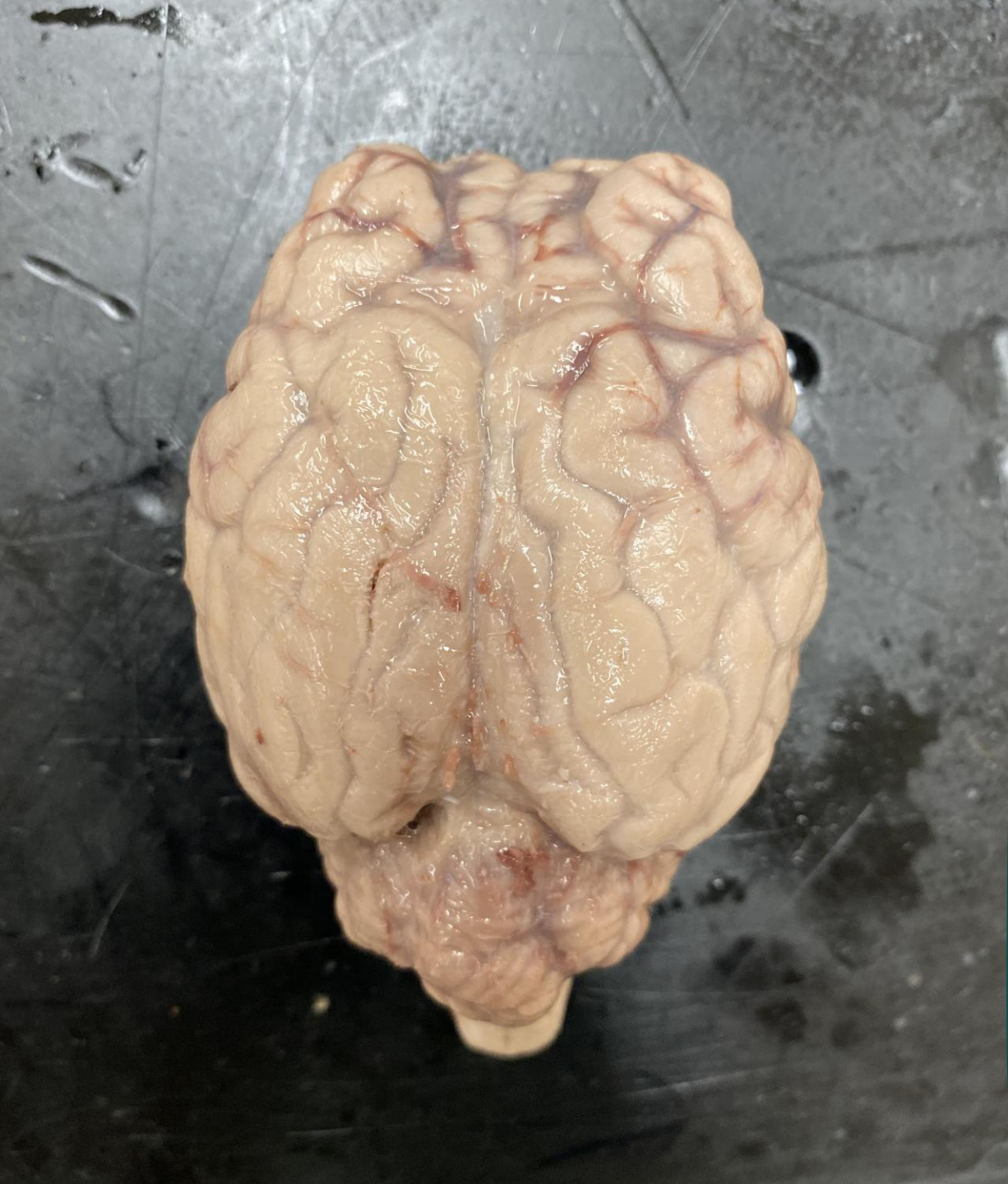

Dorsal Structures

1. Gyrus Rectus
2. Precentral Gyrus
3. Postcentral Gyrus
4. Fasciculus Gracilis
5. Fasciculus Cuneatus



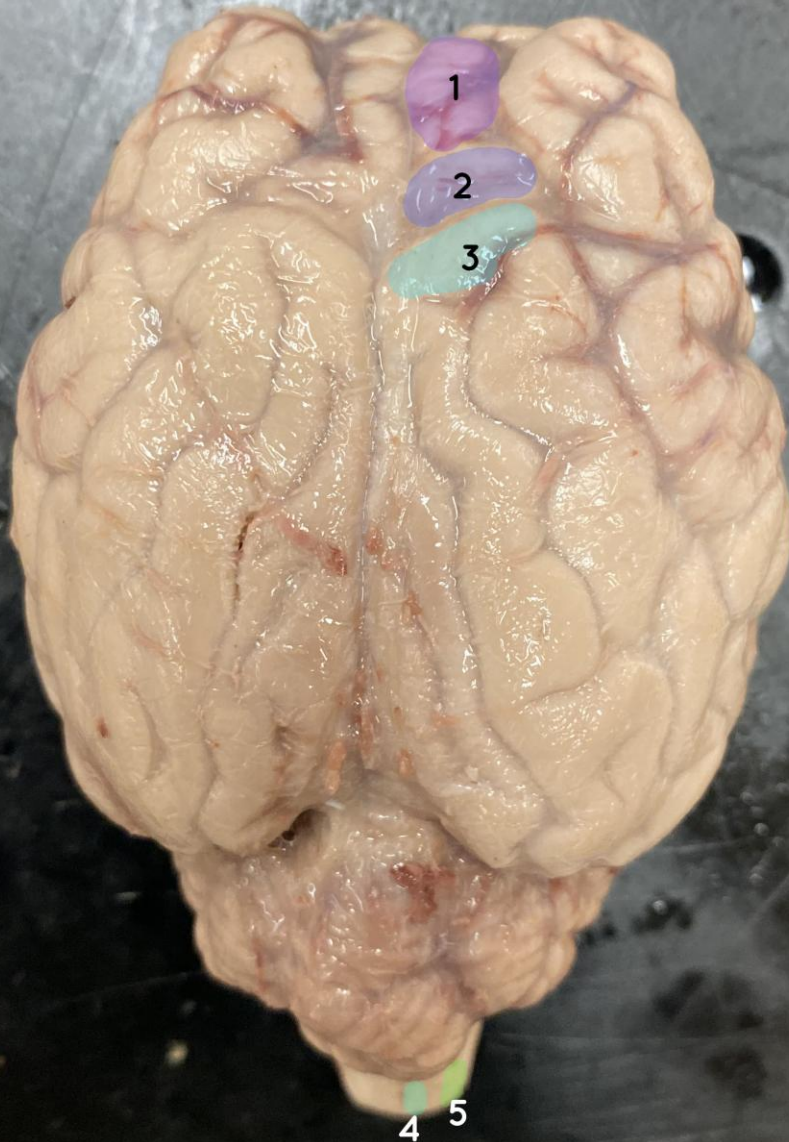

Dorsal Structures

1. Gyrus Rectus
2. Precentral Gyrus
3. Postcentral Gyrus
4. Fasciculus Gracilis
5. Fasciculus Cuneatus

Lateral Anatomy

Lateral Structures



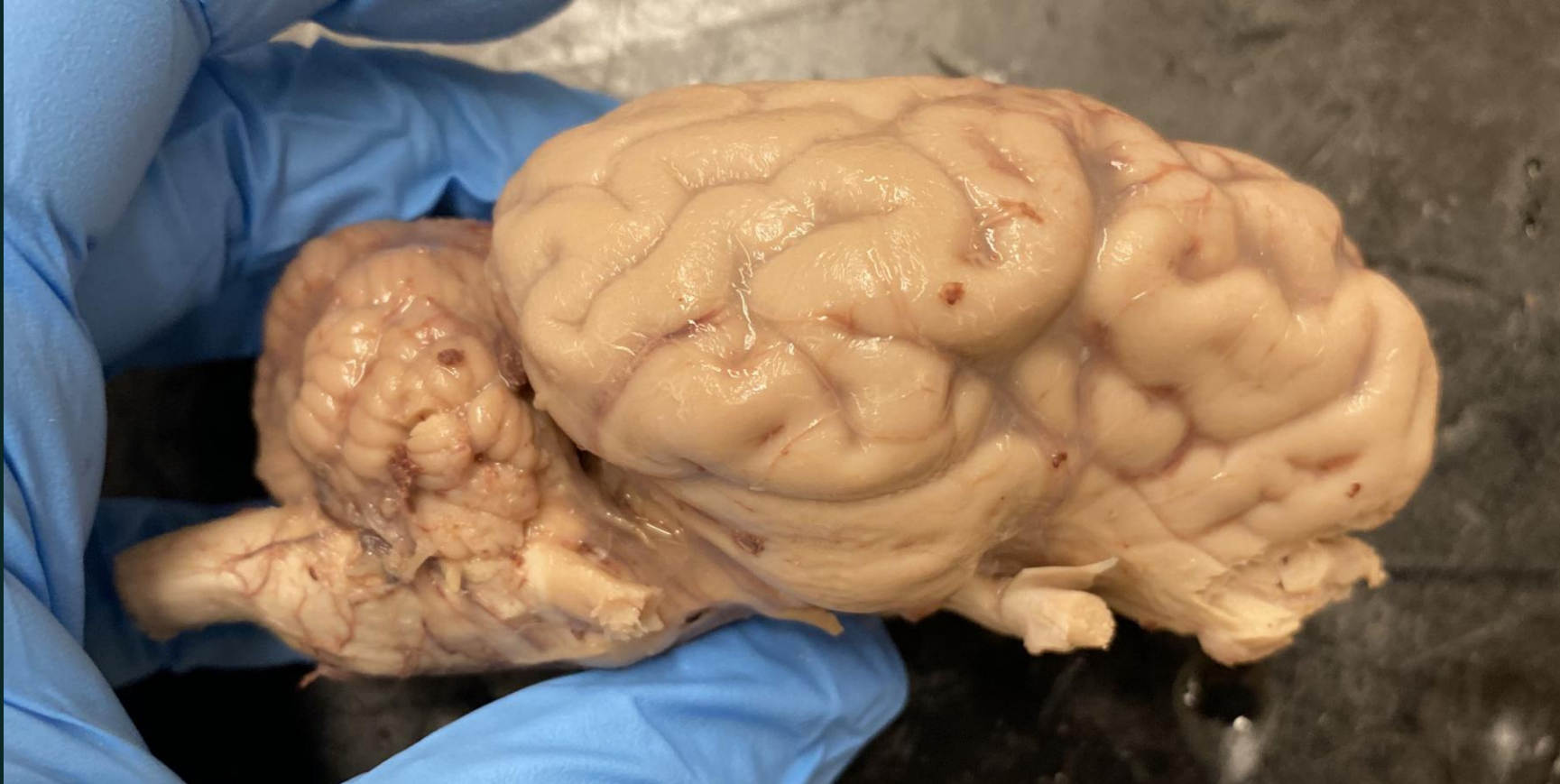

1. Olfactory Bulb
2. Orbital Gyrus
3. Insula
4. Parahippocampal Gyrus
5. Lateral (Sylvian) Fissure
6. Rhinal Fissure
7. Lateral Aperture

Lateral Structures



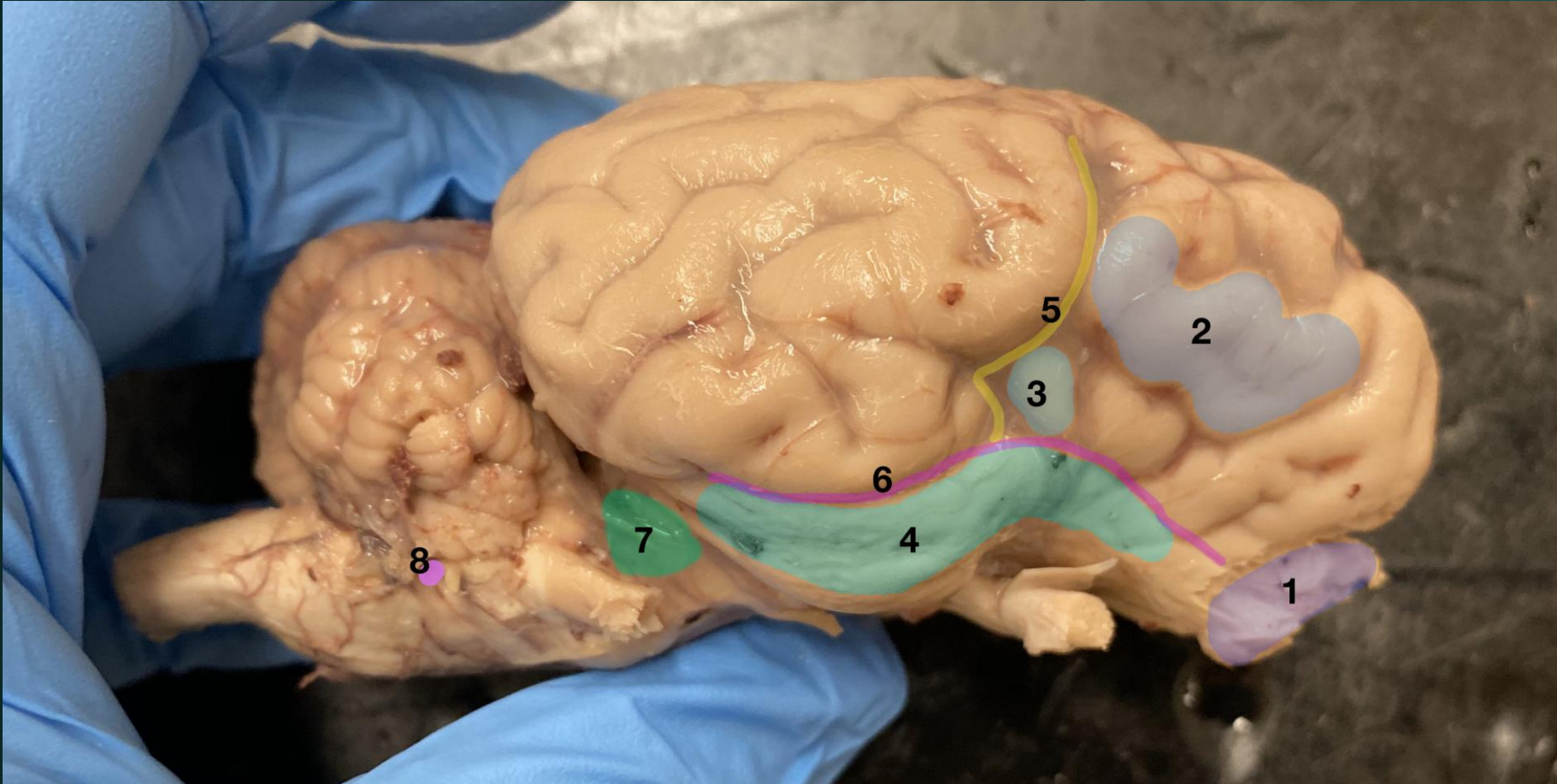

1. Olfactory Bulb
2. Orbital Gyrus
3. Insula
4. Parahippocampal Gyrus
5. Lateral (Sylvian) Fissure
6. Rhinal Fissure
7. Brachium Pontis
- 8. Lateral Aperture (space)**

The slide features a dark teal background with a dark navy blue horizontal band at the bottom. Six olive green pill-shaped graphics are arranged in two vertical columns of three, flanking the central text.

Ventral Anatomy

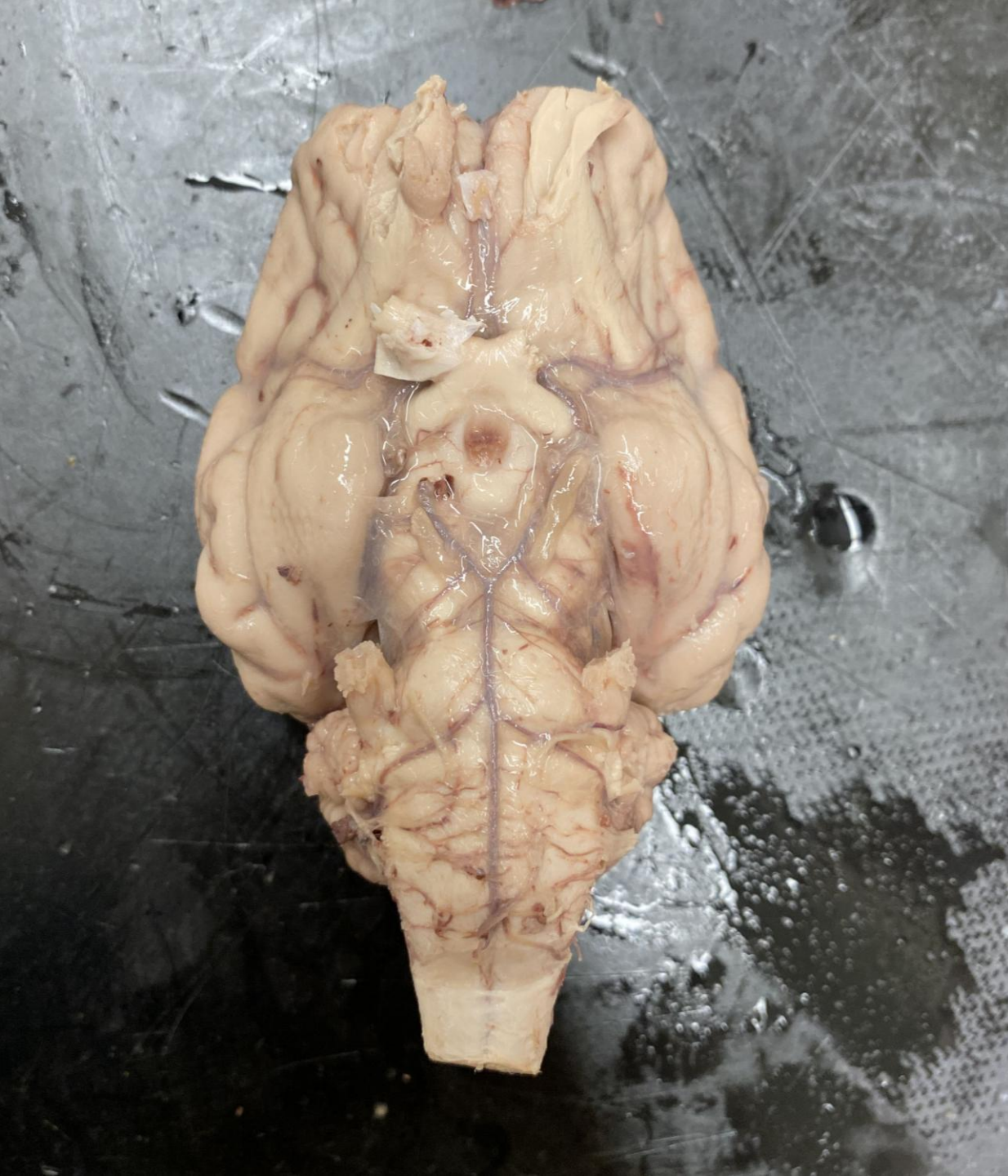

Ventral Main Structures

1. Olfactory Bulb
2. Medial Olfactory Stria
3. Lateral Olfactory Stria
4. Diagonal Band of Broca
5. Anterior Perforated Substance
6. Ventral View of Gyrus Rectus
7. Ventral View of Orbital Gyrus
8. Optic Chiasm
9. Optic Nerve
10. Optic Tract
11. Infundibulum
12. Mamillary Body
13. Ventral View of Parahippocampal Gyrus
14. Cerebral Peduncles
15. Interpeduncular Fossa
16. Pons
17. Trapezoid Body
18. Olives
19. Tractus Lateralis Minor
20. Medulla
21. Brainstem
22. Ventral Media Fissure
23. Pyramids

Ventral Main Structures

- | | |
|---|-----------------------------|
| 1. Olfactory Bulb | 14. Cerebral Peduncles |
| 2. Medial Olfactory Stria | 15. Interpeduncular Fossa |
| 3. Lateral Olfactory Stria | 16. Pons |
| 4. Diagonal Band of Broca | 17. Trapezoid Body |
| 5. Anterior Perforated Substance | 18. Olives |
| 6. Ventral View of Gyrus Rectus | 19. Tractus Lateralis Minor |
| 7. Ventral View of Orbital Gyrus | 20. Medulla |
| 8. Optic Chiasm | 21. Brainstem |
| 9. Optic Nerve | 22. Ventral Media Fissure |
| 10. Optic Tract | 23. Pyramids |
| 11. Infundibulum | |
| 12. Mamillary Body | |
| 13. Ventral View of Parahippocampal Gyrus | |



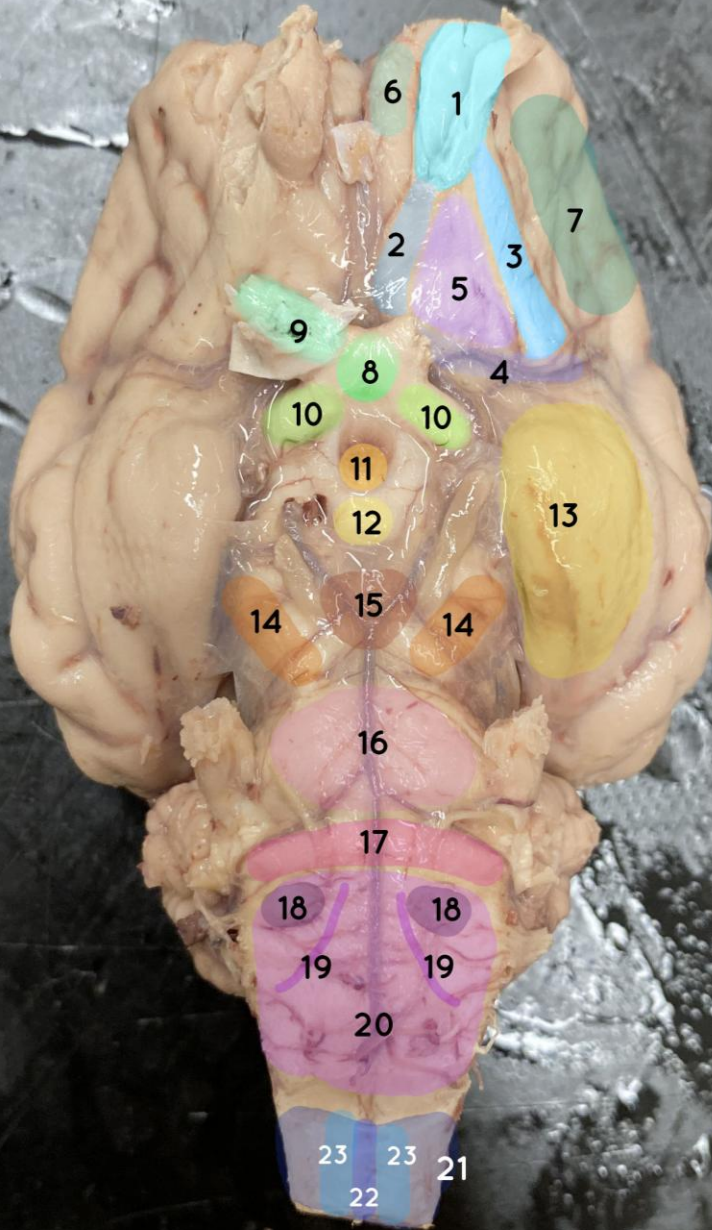

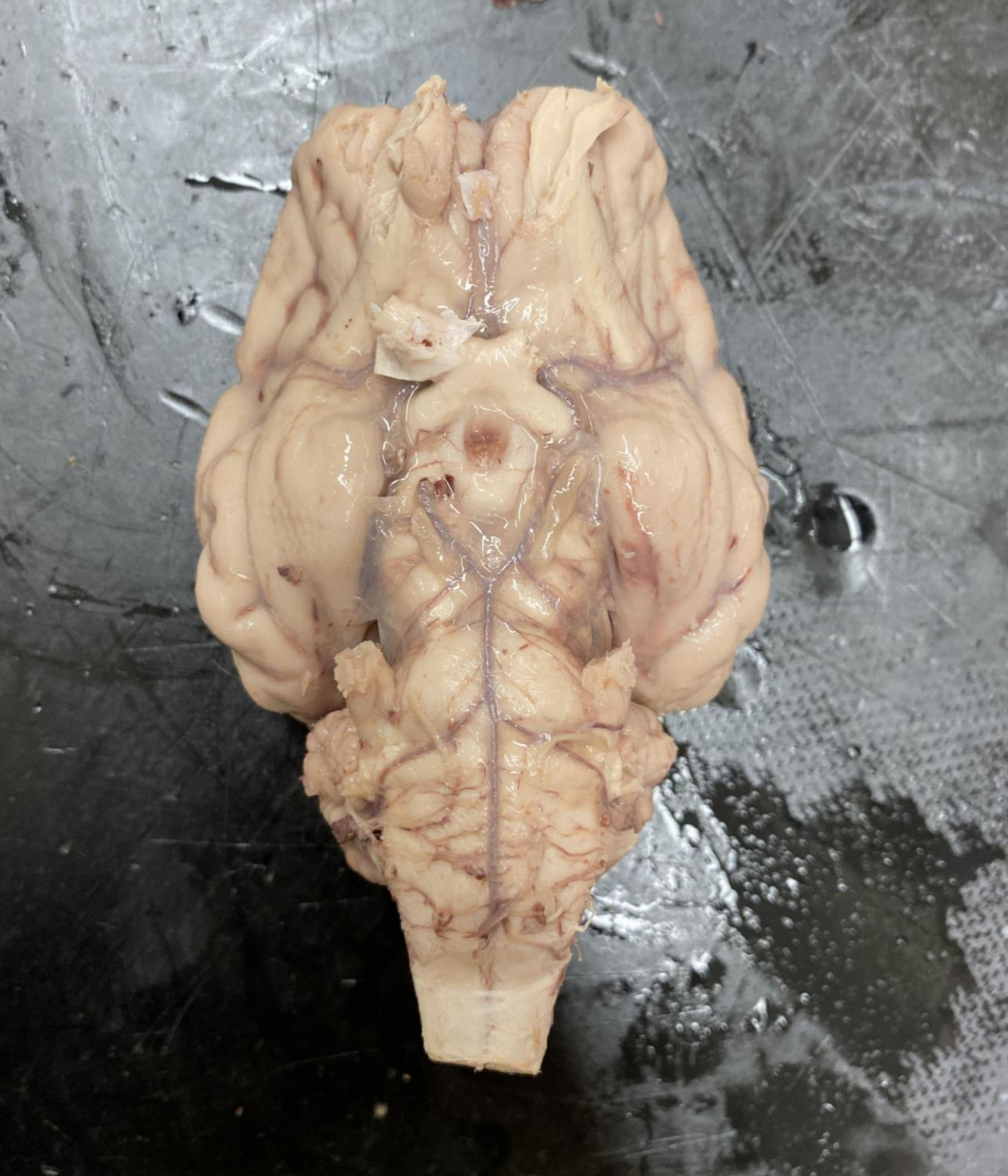

Ventral Nerves

1. Olfactory Nerve/Bulb
2. Optic Nerve
3. Oculomotor
4. Trigeminal
5. Abducens
6. Facial
7. Vestibulocochlear
8. Glossopharyngeal
9. Vagus
10. Hypoglossal (*not attached on this brain*)
11. Spinal Accessory (*not attached on this brain*)
12. Trochlear (*not visible- appears in the space between cerebrum and cerebellum*)

Ventral Nerves

1. Olfactory Nerve/Bulb
2. Optic Nerve
3. Oculomotor
4. Trigeminal
5. Abducens
6. Facial
7. Vestibulocochlear
8. Glossopharyngeal
9. Vagus
10. Hypoglossal (*not attached on this brain*)
11. Spinal Accessory (*not attached on this brain*)
12. Trochlear (*not visible- appears in the space between cerebrum and cerebellum*)



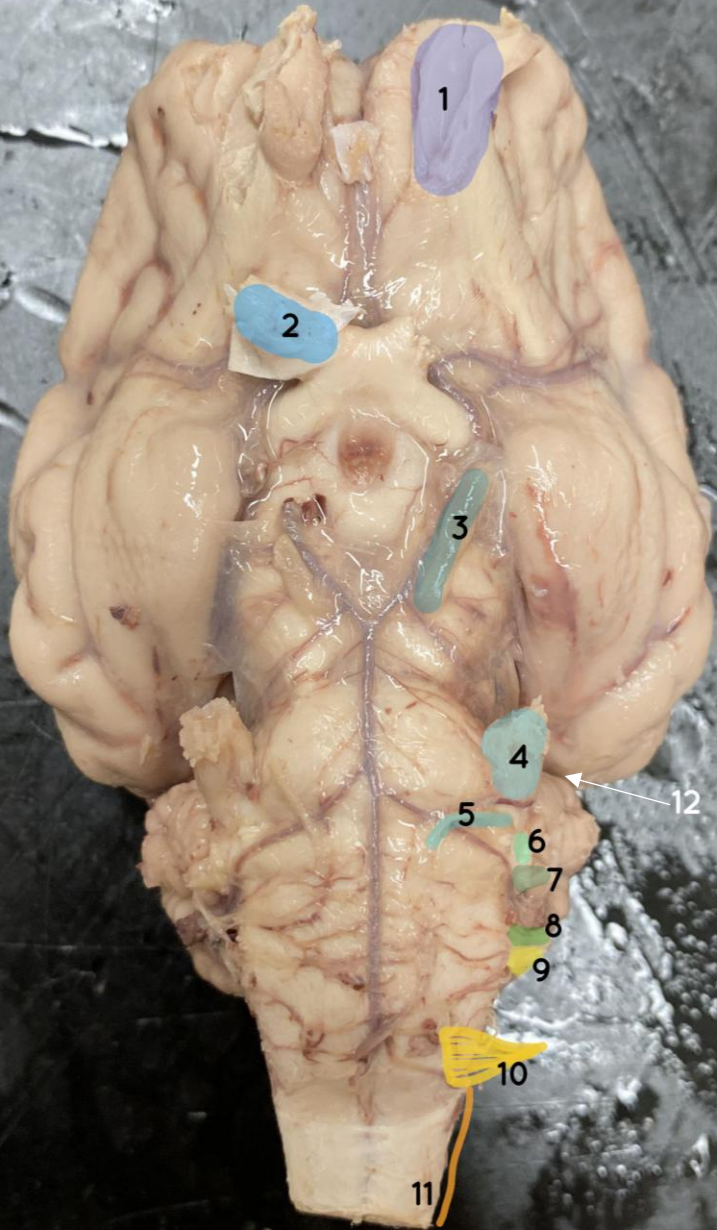

Structures You Should Know

- Abducens nerve
- Anterior perforated substance
- ~~• Brachium pontis~~
- Brain stem
- Central sulcus
- Cerebellum
- Cerebral cortex
- Cerebral hemispheres
- Cerebral peduncles
- Cisterna magna
- ~~• Corpora quadrigemina~~
- ~~• Cruciate fissure~~
- ~~• Cuneate tubercle~~
- Diagonal band of Broca
- Dorsal median fissure
- Facial nerve
- Fasciculus cuneatus
- Fasciculus gracilis
- Foramen of Lushka (or Lateral Aperture)
- Foramen of Magendie
- Frontal pole
- Glossopharyngeal nerve
- ~~• Gracile tubercle~~
- Gyrus rectus
- Hypoglossal nerve
- Hypothalamus
- Inferior colliculus
- Infundibulum
- Insula
- Interpeduncular cistern/fossa
- Lateral and medial olfactory stria
- Lateral fissure
- Mammillary body
- Medial longitudinal (interhemispheric)
- Medulla oblongata
- ~~• Occipital pole~~
- Oculomotor nerve
- Olfactory bulb/Olfactory nerve
- Olfactory sulcus
- Olive
- Optic chiasm
- Optic tract
- Orbital gyrus
- Parahippocampal gyrus
- Piriform lobe
- Pituitary gland
- Pons
- Postcentral gyrus
- Precentral gyrus
- Pyramids
- Rhinal fissure
- ~~• Rhinencephalon~~
- Spinal accessory nerve
- ~~• Superior cistern~~
- Superior colliculus
- Superior frontal sulcus
- Tractus lateralis minor
- Trapezoid body
- Trigeminal nerve
- Trochlear nerve
- Vagus nerve
- Ventral median fissure
- Vestibulo-cochlear nerve